Medical important parasitology



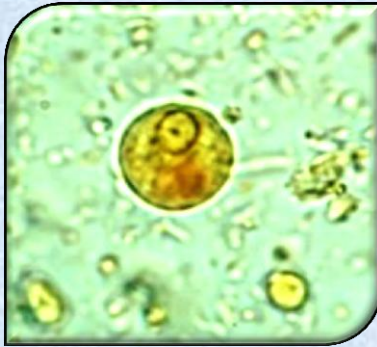

Entamoeba histolytica cyste



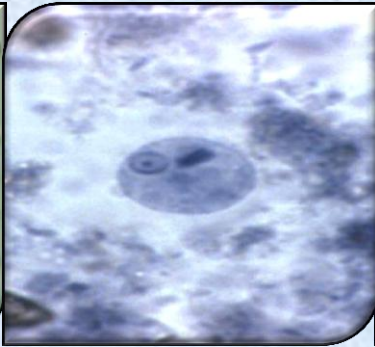

Entamoeba histolytica trophozoite



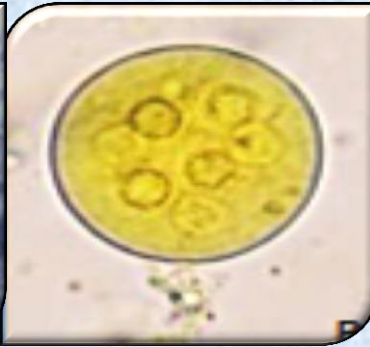

Entamoeba coli cyste



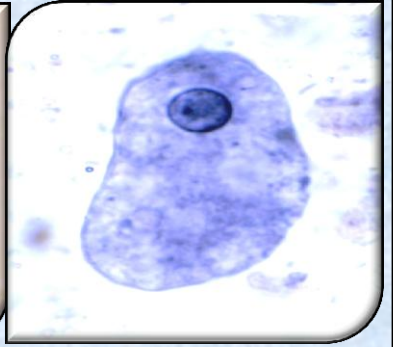

Entamoeba coli Trophozoite



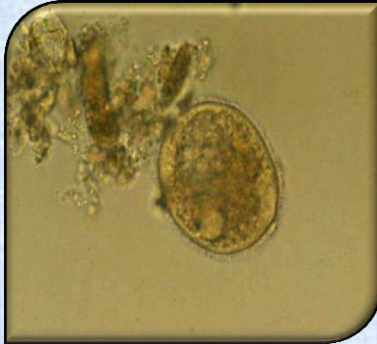

Balantidium coli cyste



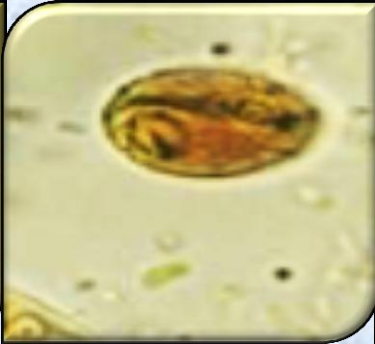

Giardia lamblia cyste



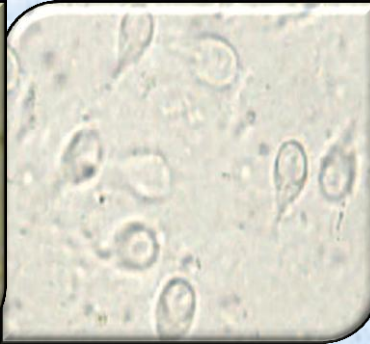

Giardia lamblia trophozoite



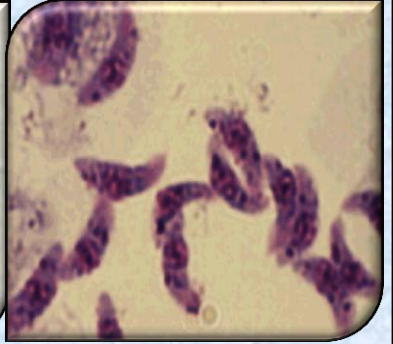

Toxoplasma gondi



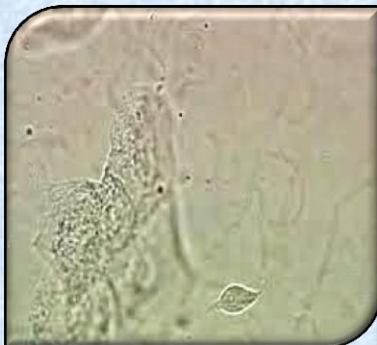

Trichomonas Vaginalis



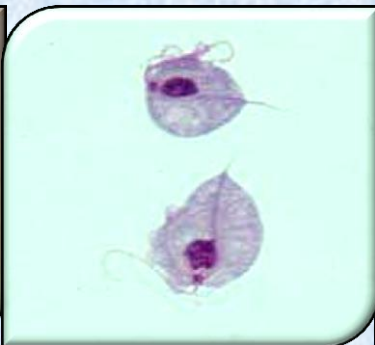

Trichomonas Vaginalis



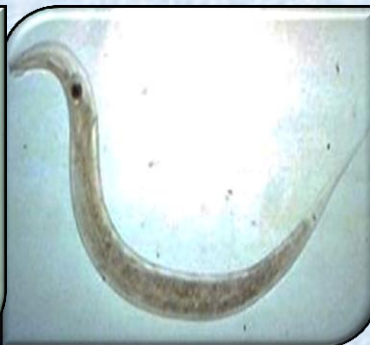

Entrobis vermicularis (adult)



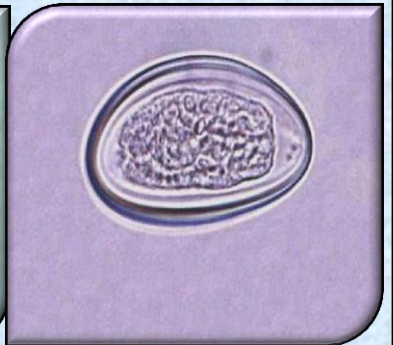

Entrobis vermicularis ova



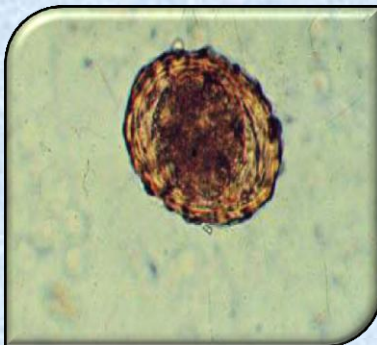

Ascaris lumbricoid Ova (fertilized)



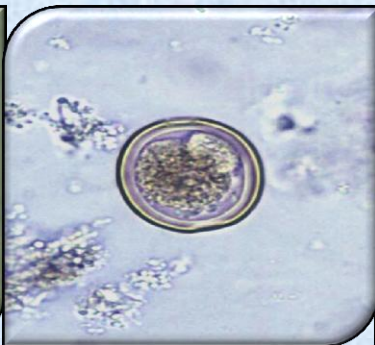

Ascaris lumbricoid Ova (fertilized)



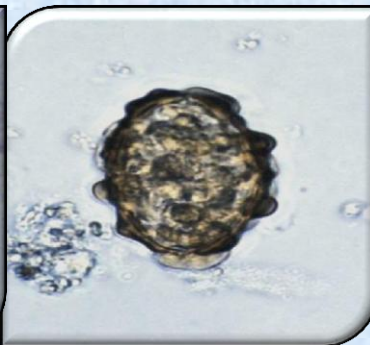

Ascaris lumbricoid Ova (unfertilized)



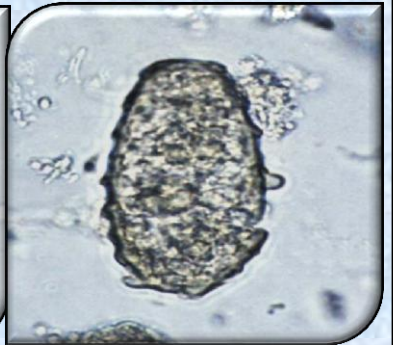

Ascaris lumbricoid Ova (unfertilized)



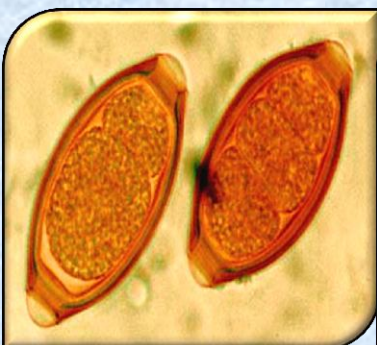

Trichuris Trichuria



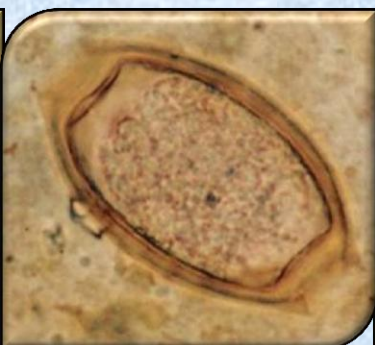

Trichuris Trichuria



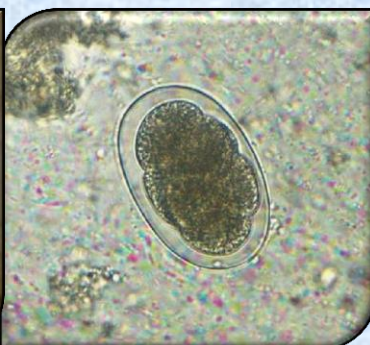

Necutor Amricns



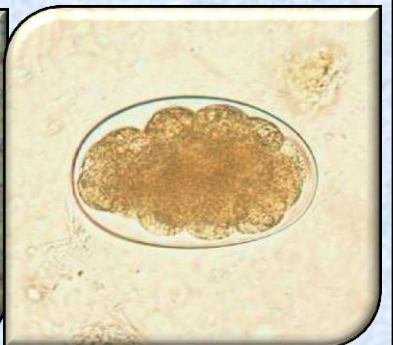

Ancylostoma Dudenal

Figure A

Taenia saginata gravid segment



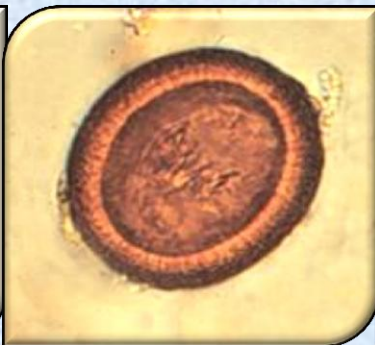

Taenia saginata eggs



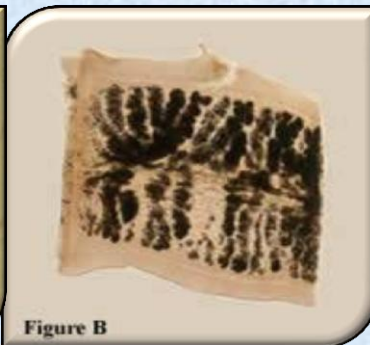

Figure B

Taenia solium gravid segment



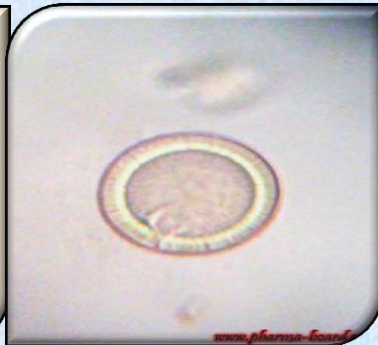

Taenia solium eggs



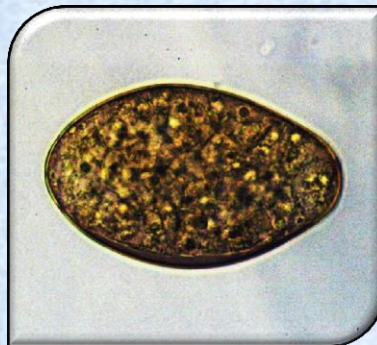

Fasciola hepatica



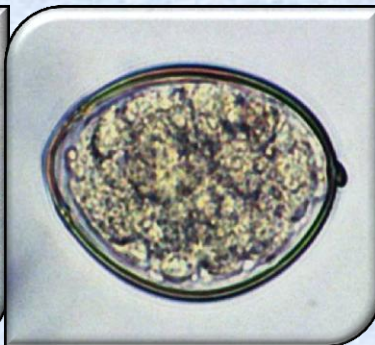

Diphyllbothrium latum



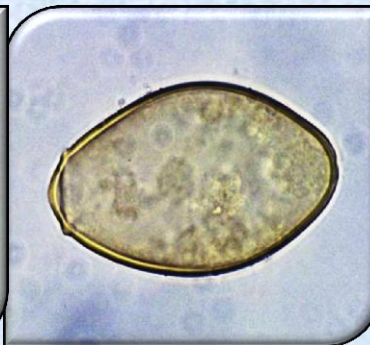

Paragonimus kellicotti

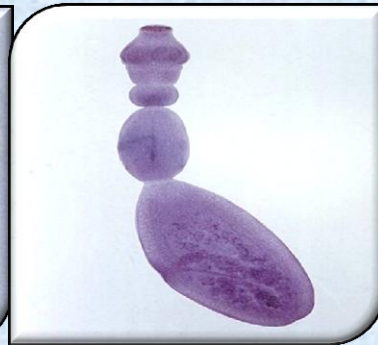

Echinococcus Granulosus



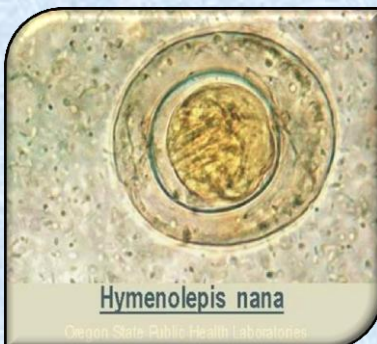

Hymenolepis nana

hymeholepis Nana eggs



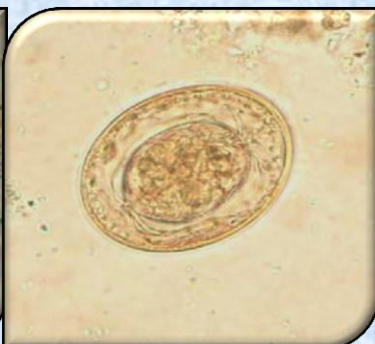

hymeholepis Nana eggs



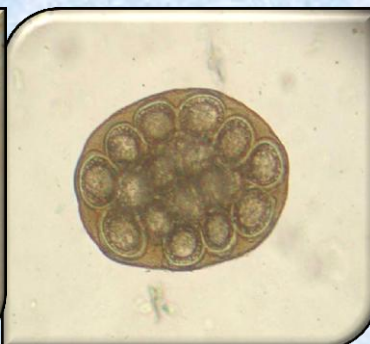

dipylidium Caninum



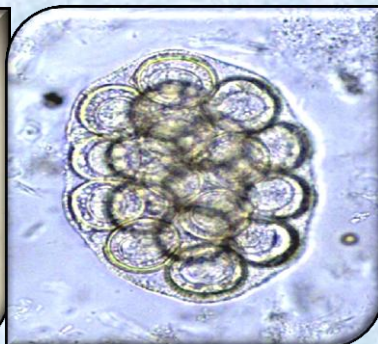

dipylidium Caninum



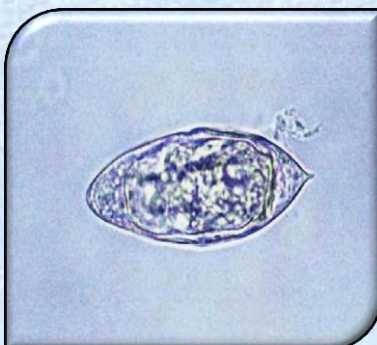

Schistosoma Haematobium ova



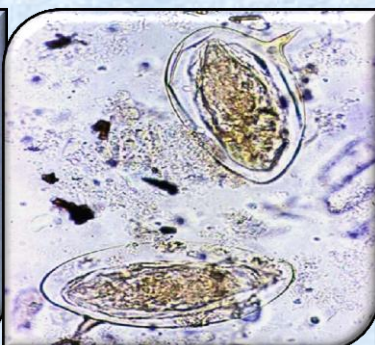

Schistosoma Mansoni



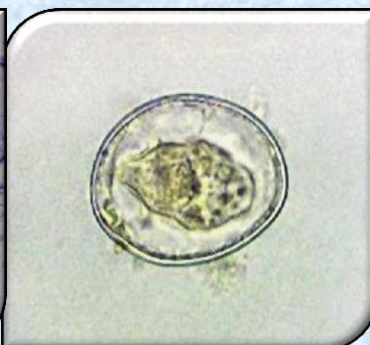

Japonicum Schistosoma



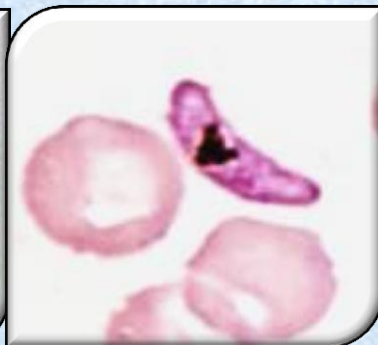

Plasmodium falciparum Gametocyte



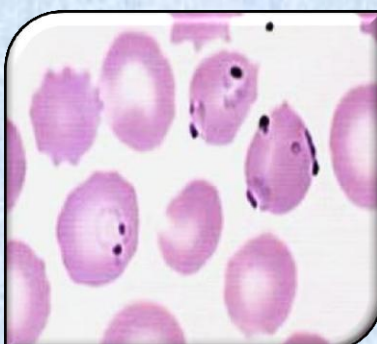

Plasmodium falciparum Rings



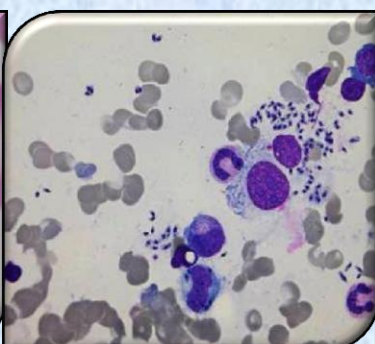

Leishmania



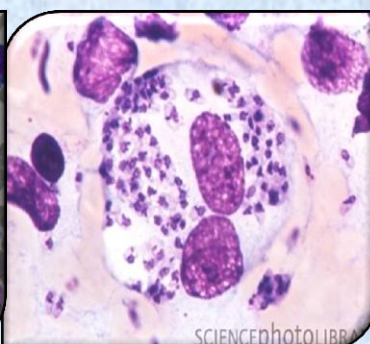

Leishmania



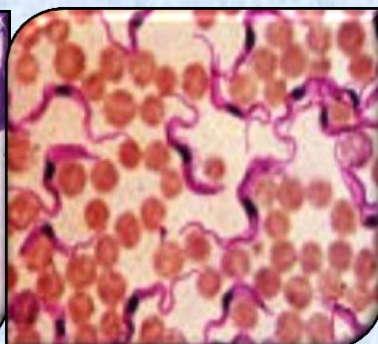

AFRICAN trypanosoma

اعداد/ يوسف حبش

Facebook/ Yousif Ali Hobish 773166493 - جامعة صنعاء ت - بكوريوس مختبرات طبية